Case report



DOI: 10.2478/aiht-2025-76-3972

# Multiple cystic echinococcosis: the importance of preventive examination and collaborative treatment

# Diana Bućan<sup>1</sup>, Marko Neveščanin<sup>2</sup>, and Ivan Bućan<sup>3</sup>

<sup>1</sup> Occupational Health Office Diana Bućan, Split, Croatia <sup>2</sup> University Hospital Centre Split, Department of Diagnostic and Interventional Radiology, Split, Croatia <sup>3</sup> University of Split, School of Medicine, Split, Croatia

[Received in March 2025; Similarity Check in March 2025; Accepted in March 2025]

This case report presents a 43-year-old worker (welder in the locksmith trade) from Bosnia and Herzegovina who was diagnosed with advanced hydatidosis during a preventive medical examination. The patient had a history of frequent close contact with dogs at home and at work and reported a long-standing sensation of heaviness in the left side of his abdomen. As part of his routine occupational health examination, he had a complete laboratory testing, abdominal ultrasound, multislice computed tomography (MSCT), and a consultation with an infectious disease specialist and abdominal surgeon. Imaging revealed multiple cystic formations in the left hemiabdomen and a cyst in segment VIII of the liver, confirming the diagnosis of multivisceral echinococcosis. The patient was promptly treated with preoperative (and postoperative) albendazole to reduce the cyst size and prevent complications. This case highlights the critical role of ultrasound in the diagnosis of hydatidosis, especially in an occupational medicine context. As part of preventive screening, ultrasound is a valuable tool for the early detection of echinococcosis in workers in high-risk environments. Early diagnosis allows for timely intervention, reducing the risk of disease progression to an advanced stage. This case underscores the importance of implementing effective epidemiological strategies, including regular screenings and awareness campaigns, in order to control the spread of echinococcosis in endemic regions.

KEY WORDS: abdomen; antibodies; occupational medicine; ultrasound

Echinococcosis, commonly known as hydatid disease, is a zoonotic infection that poses significant public health challenges worldwide, particularly in regions with extensive agriculture and intense interactions between humans and animals. It is caused by parasitic worms belonging to the Echinococcus genus, with Echinococcus granulosus being the most prevalent species implicated in human infections (1). These parasites inhabit the intestines of definitive hosts, notably domestic dogs, which excrete their eggs through faeces, facilitating the transmission to livestock and humans, especially in the endemic areas of Bosnia and Herzegovina, where traditional farming methods prevail, combined with insufficient public health measures to prevent the spread of this insidious infection. The epidemiological landscape of Bosnia and Herzegovina raises concern about the rising prevalence of echinococcosis in the general population (2). Recently, Obradović et al. (3) reported that cystic echinococcosis is endemic in the area of the Federation of Bosnia and Herzegovina, very similar to the other countries in the Mediterranean area. The repercussions of this disease extend beyond health implications as it may diminish livestock productivity and adversely affect local farmers and economies.

This case report presents a detailed review of echinococcosis progression in a patient that reached an advanced stage due to delayed diagnosis. The multivisceral manifestations of this disease, which are the focal point of this paper, present considerable therapeutic challenges due to their broad impact on multiple organ systems, frequently requiring complex surgical interventions and full follow-up.

# **CASE REPORT**

## Patient history

As a welder in a locksmithing company where he had worked for nine years, a 43-year-old male patient residing in a rural region of Bosnia and Herzegovina sought consultation during a regular examination due to persistent discomfort for the past five months and a significant sensation of fullness in the left upper quadrant of his abdomen. The patient reported considerable exposure to dogs in both his domestic (since childhood) and occupational environment. He denied having any significant medical history or prior serious health complications but conceded to experiencing

**Corresponding author**: Diana Bućan, Occupational Health Office, Vukovarska 167b, 21000 Split, Croatia, E-mail: specordbucan@gmail.com

occasional abdominal pain for several months, which he often dismissed owing to the absence of pronounced symptoms typically suggestive of a more severe condition, except on two occasions, when he was given dietary advice and antispasmodics.

#### **Diagnostic procedure**

Palpation of the abdomen revealed enlarged liver by two centimetres in the midclavicular line and painful tenderness in the left hemiabdomen. After a detailed medical history and physical examination, the patient underwent complete laboratory and diagnostic imaging, including blood tests to evaluate liver function, inflammatory markers (C-reactive protein, and erythrocyte sedimentation rate), serological tests for parasite-specific antibodies, and imaging. The complete blood count (CBC), biochemistry (total protein, albumin, globulin, total bilirubin, direct and indirect bilirubin, transaminases, total cholesterol, triglycerides, high and low density lipoproteins), and urine analysis were within the reference values. Initial laboratory assessments revealed mild eosinophilia (result: 8.8 % ( $0.73 \times 10^9$ /L; reference range: 0–7 % (0.00–  $0.43 \times 10^9$ /L), arousing suspicion of a parasitic infection. Considering the patient's occupational hazards and lifestyle factors, these findings necessitated further diagnostic procedure. Serological tests (IHA - immuno-haemagglutinated method) targeting specific antibodies against Echinococcus antigens returned positive results, confirming the clinical suspicion of echinococcosis (Table 1, first row, baseline).

Abdominal ultrasound indicated the presence of multiple cystic formations in the left hemiabdomen and a cyst in in segment VIII of the liver (right lobe, subdiaphragmatic), measuring  $10.5 \times 8$  cm (Figure 1). This prompted a comprehensive differential diagnosis to rule out other potential cystic lesions, such as liver abscess or simple, neoplastic, or congenital cysts.

Subsequent multislice computed tomography (MSCT) corroborated the initial findings and revealed multivisceral echinococcal lesions consistent with advanced hydatid disease

(Figure 2). It showed multilocular cysts with thick septa in the liver and left hemiabdomen, indicative of longstanding and active *Echinococcus* infection.

#### Treatment and follow-up

Based on the MSCT images, the therapeutic protocol was established in consultation with an infectious disease specialist and abdominal surgeon. Prior to surgical intervention, the patient was receiving 400 mg of albendazole twice a day for four weeks, in line with established therapeutic protocols aimed at suppressing the echinococcal parasite. Followed a 14-day break and another round of four-week albendazole treatment. This prophylactic measure aimed at minimising the risk of intraoperative dissemination of echinococcal larvae, which can occur if the cysts are damaged during surgery.

The surgical intervention involved careful resection of all multiple cystic formations, treatment of the descending colon, left nephrectomy, and pericystectomy in segment VIII of the liver.

The postoperative recovery phase was uneventful, which is often considered a favourable outcome following such an invasive procedure. The patient had no signs of complications or disease recurrence. To ensure the eradication of any residual larvae, the patient was prescribed 400 mg of albendazole twice a day for 14 days.

The follow-up imaging 12 months after surgery, including both ultrasound and MSCT scans, was reassuring, as it revealed no recurrence of lesions (Figure 3). In addition, antibody titres for *Echinococcus granulosus* measured four and 12 months after surgery showed a decreasing trend and reached the reference range 28 months after surgery (Table 1).

Because of invasive surgery and physical requirements of the workplace, the worker was permanently prohibited from working at a height above three meters and lifting and carrying loads above 10 kg.

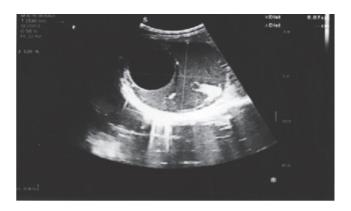

Figure 1a Right hepatic lobule with hypoechoic avascular formation (cyst)

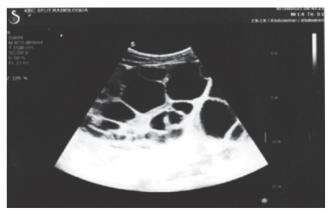

Figure 1b Left hemiabdomen entirety filled with multiple cystic septated formations

Echinococcus granulosus/antibodies	Result	Value	Reference value	Unit	Method
Baseline test	positive	≥1:5120	<1:160	titre	IHA
4 months after surgery	positive	1:1280	<1:160	titre	IHA
12 months after surgery	positive	1:320	<1:160	titre	IHA
28 months after surgery	positive	1:160	<1:160	titre	IHA

Table 1 Antibody titres for Echinococcus granulosus before and after surgery

IHA - immuno-haemagglutinated method

# DISCUSSION

Our case illustrates the clinical complexities and diagnostic challenges associated with multivisceral echinococcosis, a condition that complicates patient management due to its propensity to affect multiple organ systems simultaneously. The liver and lungs are typical primary sites of infection, yet diagnostic imaging should go beyond these organs if multiple large cystic formations in the abdomen are revealed, particularly in cases suspected of advanced disease progression (4, 5). These large cysts can cause additional

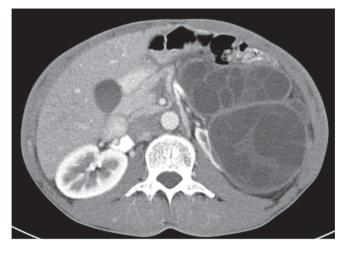

complications, including abdominal pain and gastrointestinal obstruction and require a proactive and vigilant approach from healthcare providers (6, 7).

In this regard, ultrasound has emerged as an invaluable initial screening tool for non-invasive detection and characterisation of hydatid cysts, thanks to real-time imaging that allows immediate assessment of fluid dynamics within the cysts.

A step further is the MSCT imaging, as it not only shows the precise location and extent of the lesions, but can also identify potential complications such as cyst rupture or secondary infection,

Figure 2 Contrast-enhanced MSCT of the abdomen and pelvis with cystic lesion in the liver and multiple lesions in the left hemiabdomen

Figure 3 Postoperative contrast-enhanced MSCT of the abdomen and pelvis without cystic lesion 12 months after surgery

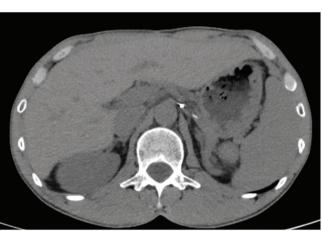

which pose significant risks to the patient if not addressed promptly (8, 9).

The preoperative administration of albendazole is a standard protocol in managing echinococcosis (10), aimed at suppressing parasite viability and minimising potential intraoperative complications associated with cyst manipulation. How effective this pharmacological intervention will be in decreasing cyst size determines the surgical strategy, which can ultimately improve treatment outcome. However, it is imperative to closely monitor patients for any adverse reactions to the medication, as its systemic effects may complicate the clinical scenario.

An effective treatment plan for patients diagnosed with echinococcosis requires a collaborative, multidisciplinary approach that should involve an infectious disease specialists, a radiologist, a surgeon, and an anaesthesiologist.

Moreover, it is important to strengthen epidemiological surveillance and develop national guidelines aimed at controlling echinococcosis in endemic regions (2, 11). Collaboration with local governments and non-governmental organisations can further optimise resource allocation, provide training for healthcare providers, and facilitate the implementation of vaccination programs for livestock as significant reservoirs of the parasite. By adopting a multifaceted strategy rooted in education, prevention, and treatment, the incidence of echinococcosis can be significantly reduced and vulnerable populations protected from its debilitating consequences.

## Acknowledgements

We wish to thank our patient for granting a written informed consent for the publication of this case report and any accompanying images.

## REFERENCES

 Eckert J, Deplazes P. Biological, epidemiological, and clinical aspects of echinococcosis, a zoonosis of increasing concern. Clin Microbiol Rev 2004;17:107–35. doi: 10.1128/CMR.17.1.107-135.2004

- Obradović Z, Zerem E, Beslagić Z, Susić A. Ehinokokoza u Bosni i Hercegovini [Echinococcosis in Bosnia and Herzegovina, in Bosnian]. Med Arh 2006;60:259–62. PMID: 16761523
- Obradovic Z, Katica M, Muftic A, Konjo H, Smajovic A, Sljivo E. Retrospective study of cystic echinococcosis (2016–2020) in the Federation of Bosnia and Herzegovina. Acta Vet Eurasia 2023;49:36– 43.
- Bhutani N, Kajal P. Hepatic echinococcosis: A review. Ann Med Surg 2018;36:99–105. doi: 10.1016/j.amsu.2018.10.032
- Lupia T, Corcione S, Guerrera F, Costardi L, Ruffini E, Mornese Pinna S, De Rosa FG. Pulmonary echinococcosis or lung hydatidosis: A narrative review. Surg Infect 2021;22:485–95. doi: 10.1089/ sur.2020.197
- Syllaios A, Schizas D, Koutras A, Zotos PA, Davakis S, Vailas M, Hasemaki N, Triantafyllou E, Georgiou C. Abdominal pain caused by a giant liver hydatid cyst and the management of the residual cavity in a tertiary public hospital in Greece. Pan Afr Med J 2019;34:11. doi: 10.11604/pamj.2019.34.11.17198
- Azizoğlu M, Aydogdu B, Kamci TO, Arslan S, Basuguy E, Bilici S, Okur MH. Analysis of complications of a neglected disease: 13 years of experience with liver hydatid cysts in a high-volume hospital. Medicina 2024;60:1696. doi: 10.3390/medicina60101696
- Wu LP, Mu L, Si M, Xu J, Ciren G, Cai L. Application of multi-slice computed tomography for the preoperative diagnosis and classification of pulmonary cystic echinococcosis. Pathogens 2021;10:353. doi: 10.3390/pathogens10030353
- Baykan AH, Aydin E, Koc M, Sahin H, Karul A, Baykan ME, Ikizceli T, Erturk SM. Hydatid disease: imaging, treatment, and beyond. Clin Radiol 2025;80:106748. doi: 10.1016/j.crad.2024.106748
- Velasco-Tirado V, Alonso-Sardón M, Lopez-Bernus A, Romero-Alegría A, Burguillo FJ, Muro A, Carpio-Pérez A, Muñoz Bellido JL, Pardo-Lledias J, Cordero M, Belhassen-García M. Medical treatment of cystic echinococcosis: systematic review and meta-analysis. BMC Infect Dis 2018;18:306. doi: 10.1186/s12879-018-3201-y
- Omeragić J, Goletić T, Softić A, Goletić Š, Kapo N, Soldo DK, Šupić J, Škapur V, Čerkez G, Ademović E, Semren O, Alić A. First detection of Echinococcus multilocularis in Bosnia and Herzegovina. Int J Parasitol Parasites Wildl 2022;19:269–72. doi: 10.1016/j. ijppaw.2022.11.005

## Multicistična ehinokokoza: podcijenjena bolest i važnost preventivnog pregleda

Ovaj prikaz slučaja predstavlja 43-godišnjeg radnika iz Bosne i Hercegovine (endemsko područje za ehinokokozu), kojemu je na preventivnom liječničkom pregledu dijagnosticirana uznapredovala hidatidoza. Pacijent je imao česte bliske kontakte sa psima i kod kuće i na radnom mjestu te je izvijestio o dugotrajnom osjećaju težine na lijevoj strani trbuha. U sklopu rutinskoga zdravstvenog pregleda kod specijalista medicine rada provedena je kompletna laboratorijska obrada, ultrazvuk abdomena, višeslojna kompjutorizirana tomografija (MSCT) te konzultacije infektologa i abdominalnoga kirurga. Slikovnim pretragama otkrivene su multicistične tvorbe u lijevom hemiabdomenu i cista u jetri, što je potvrdilo dijagnozu multivisceralne ehinokokoze. Pacijent je liječen preoperativno (i postoperativno) albendazolom kako bi se smanjila veličina ciste i spriječile komplikacije prije operacije. Ovaj je slučaj još jednom potvrdio ključnu ulogu ultrazvuka u dijagnozi hidatidoze, osobito u kontekstu specijalista medicine rada. Ultrazvučna dijagnostika, kao dio preventivnoga pregleda, vrijedan je alat za rano otkrivanje ehinokokoze u radnika iz rizičnih okružja. Rana dijagnoza omogućuje pravovremenu intervenciju, smanjujući rizik od uznapredovalih stadija bolesti. Stoga je provedba učinkovitih epidemioloških strategija, uključujući redovite preglede i kampanje podizanja svijesti, iznimno važna kako bi se kontroliralo širenje ehinokokoze u endemskim područjima.

KLJUČNE RIJEČI: abdomen; hidatidoza; medicina rada; protutijela; ultrazvuk